Cardiovascular Ultrasound

Research

Duplex scan in patients with clinical suspicion of deep venous thrombosis

Aguinaldo de Oliveira, Graciliano J França, Enrique A Vidal, Paulo SDB Stalke and Liz AV Baroncini*

Address: Federal do Paraná University, Faculdade de Mecidina, Department of Surgery, Rua XV de Novembro 1299, Centro. CEP:80060-000 Curitiba, Paraná, Brazil

Email: Aguinaldo de Oliveira - aguinaldo@onda.com.br; Graciliano J França - gracilianojf@terra.com.br; Enrique A Vidal - ea-vidal@uol.com.br; Paulo SDB Stalke - psstahlke@gmail.com; Liz AV Baroncini* - lizandreabaroncini@hotmail.com

* Corresponding author

Published: 20 October 2008

Cardiovascular Ultrasound 2008, 6:53 doi:10.1186/1476-7120-6-53

This article is available from: http://www.cardiovascularultrasound.com/content/6/1/53

© 2008 de Oliveira et al; licensee BioMed Central Ltd.

This is an Open Access article distributed under the terms of the Creative Commons Attribution License (http://creativecommons.org/licenses/by/2.0), which permits unrestricted use, distribution, and reproduction in any medium, provided the original work is properly cited.

Abstract

Background: The incidence of deep venous thrombosis is 0.6/1000 habitants and when symptomatic its diagnosis by duplex scan has 100% sensitivity and 98% specificity.

Objectives: The aim of this study was to evaluate the findings of the duplex scan in patients with clinical suspicion of deep venous thrombosis.

Methods: 239 consecutive outpatients (59.2 ± 18.6 years, 164 female) were evaluated by duplex scan.

Results: According to symptoms 101 (42.3%) were related to the right lower limb; 113 (47.3%) to the left lower limb; and 25 were related to both lower limbs. Forty-eight patients presented a normal duplex scan. Venous thrombosis was found in 117 patients (0.49; Cl 0.43-0.55): 75 with deep venous thrombosis (DVT), 22 with superficial venous thrombosis (SVT) and 20 with both DVT and SVT. Other pathologies were found in 74 patients. Among patients with DVT the most involved veins were below the knee. Among patients with SVT, 20 (47.6%) showed progression to the deep venous system: 9 (45%) by perforans veins; in 6 by saphenous-femoral junction (30%); and in 5 (25%) by saphenous-popliteal junction.

Conclusion: Deep venous and superficial venous thromboses were diagnosed in 49% of cases. In 30.9% of cases, the duplex scan indicated other pathologies.

Background

Deep venous thrombosis (DVT) is a frequent and potential fatal disease with estimated incidence of 0.6 cases per 1000 inhabitants/year in our environment; 0.8 cases per 1000 inhabitants/year in the USA; and 0.9 cases per 1000 inhabitants/year in Sweden [1]. The incidence of DVT is similar in males and females and increases dramatically with age from about 2-3 per 10000 person years at age 30-49 to 20 per 10000 person years at age 70-79 and around 40% of cases of DVT are idiopathic [2]. The diagnosis of symptomatic deep venous thrombosis (DVT) is well established using duplex scanning, with a sensitivity of 100% and specificity of 98% for proximal DVT, and 94% sensitivity and 75% specificity for distal venous

Open Access

Received: 29 August 2008 Accepted: 20 October 2008

Table	I. Clinical	narameters	for per	forming	duplex scann
i able	1: Chinicai	parameters	ior per	iorning	uuplex scallin

Clinical parameter	N – %
Limb swelling	201 – 84.1%
Calf or thigh pain	121 – 50,6%
Tenderness	15 – 6.2
Cyanosis	10-4.1%
Cellulitis	10-4.1%
Venous stasis	9 – 3.7%
Joint pain	5 – 2%

thrombosis [1]. We performed this study to evaluate the findings of duplex scan in patients with clinical suspicion of DVT.

Materials and methods

Two hundred thirty-nine consecutive symptomatic outpatients (59.2 ± 18.6 years, 164 female) with clinical suspicion of DVT (calf or thigh pain, limb swelling, tenderness, cyanosis, cellulites, venous stasis or joint pain) where evaluated by duplex scan, including iliac veins. Information on demographic characteristics and risk factors were collected using a structured questionnaire elaborated by Non-Invasive Methods Department of Brazilian Society of Angiology and Vascular Surgery. The data also included symptoms, site of DVT, normal or pathologic duplex scan, and other found pathologies. Measurements were taken with a high-resolution B-mode ultrasonography (Philips Medical Systems' Envisor C platform) with a broadband width linear array transducer L 3-12 MHz. Sonography and readings were carried out by trained and certified sonographers. Briefly, the vein compressibility, the presence or not of venous flow, the presence or not of venous thrombus and the response to distal compression maneuver were recorded.

Statistical analysis

Results were expressed as percentages with 95% CI.

Results

Clinical parameters indicating duplex scan are displayed on Table 1. According to symptoms, 101 (42.3%) were related to right lower limb; 113 (47.3%) to left lower

Table 2	2: Inciden	ce of other	pathologies
---------	------------	-------------	-------------

limb; and 25 were related to both lower limbs. Forty-eight patients presented a normal duplex scan. Venous thrombosis was found in 117 patients (0.49; CI 0.43-0.55): 75 with DVT, 20 with both superficial venous thrombosis (SVT) and DVT, and 22 with SVT alone. Other pathologies were found in 74 patients. Among other pathologies, old thrombosis was most frequent (23 cases; 31%), followed by edema (18 cases; 24.4%) (Table 2 & Figures 1, 2, 3, 4, 5, and 6). Among patients with DVT the most involved veins were below the knee, followed up by popliteal vein, superficial femoral vein and common femoral vein. Among patients with SVT, in 20 (47.6%) there was progression to the deep venous system: in 9 (45%) by perforans veins; in 6 by saphenous-femoral junction (30%); and in 5 (25%) by saphenous-popliteal junction. We did not perform contrast venography after duplex scan. The decision about medical treatment and follow-up of each patient was made by the referring physician according to individual needs. But in our setting physicians generally request only the duplex scan without complementation for clinical suspicion of DVT and the management of patients is performed in accordance with the results of the duplex scan. Therefore, it was not possible to calculate the sensitivity, specificity and accuracy of this method in the present study.

Discussion

In a systematic review [2], the incidence of DVT in the entire general population is approximately 5 per 10000 per year of which 2 per 10000 are idiopathic. An additional 1-2 per 10000 have a new DVT combined with pulmonary embolism. In pregnant women the incidence of venous thrombosis is 1 in 1000 - 20000 pregnancies [3]. Fast and accurate diagnosis of DVT allows for immediate treatment and improves clinical outcome. Chronic complications include recurrent thrombosis, post-thrombotic syndrome and chronic pulmonary hypertension [4-6]. In addition, in a recent cohort analysis of 4890 patients Huerta et al [7] found that an episode of venous thromboembolism is associated with a slight increased risk of myocardial infarction and increased risk of overall deaths during the first year after a venous thromboembolism episode. The modalities to diagnose DVT have improved substantially over the past decade. However, since DVT

Other pathologies	N – %
Old thrombosis	23 – 31%
Edema	18-24.4%
Baker's cist	15 – 20.2%
Haematoma	6 – 8.1%
Inflammatory process	6 – 8.1%
Extrinsic compression	5 – 6.8%
Intramuscular liquid collection (haematoma or abscess or synovial fluid)	I – I.3%

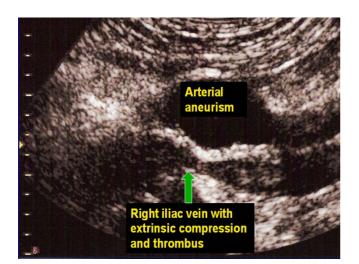

Figure 1 Extrinsic compression of iliac vein by arterial aneurism.

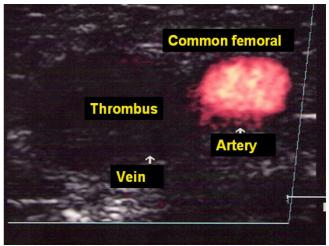

Figure 3 Thrombosis of common femoral vein.

cannot be diagnosed solely by history and physical examination and requires specialist investigation, the role of duplex scan is crucial. Duplex scan can correctly diagnose deep and superficial venous thrombosis and can also precisely identify other pathologies such as Baker's cyst, haematoma, extrinsic compression and edema. In addition, with increasing frequency, physicians are requesting duplex scan to detect lower extremity DVT in the event of suspected pulmonary embolism, even in the absence of leg symptoms. In a study to determine the incidence of DVT in a high-risk group of ICU patients receiving DVT prophylaxis, a duplex scan was performed in 102 subjects [8]. Twelve patients receiving DVT prophylaxis were doc-

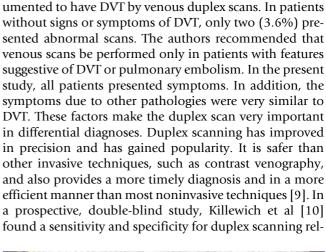

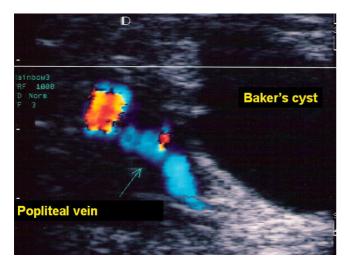

Figure 2 Baker's cyst.

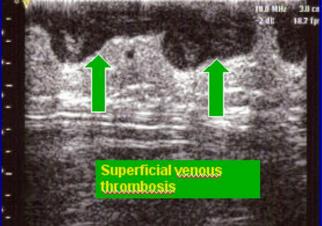

Figure 4 Superficial venous thrombosis.

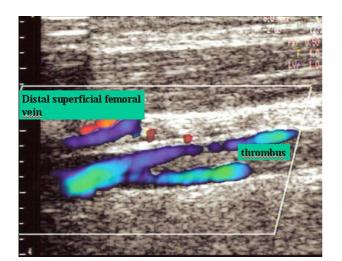

Figure 5 Distal femoral superficial vein with partial thrombus in vein lumen.

ative to contrast venography of 85–95%. For deep venous thrombosis below the knee, Miller et al [11] found a sensitivity and specificity for duplex scanning relative to contrast venography of 85.2%–99.2%. In the present study we did not perform contrast venography after the duplex scan. The referring physician's decision to continue the investigation or not was based on the duplex scan results. However, as previously mentioned, in our environment the physicians only request the scan in the case of suspicion of DVT. Currently, it is not common to request a contrast venography after a duplex scan. Consequently, the definitions of sensitivity, specificity, accuracy, and negative and positive predictive values are not adequate in this study. As a non-invasive technique, it is the method of

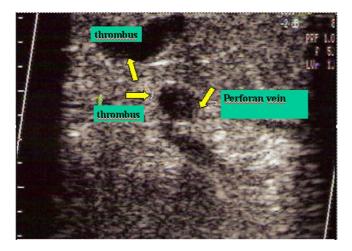

Figure 6 Thrombosis of perforan vein.

choice for high-risk patients. For example, in haemodialysis patients, with haemostatic disorders, duplex scanning could be performed safely [12]. In cancer patients, duplex scanning is the method of choice for the diagnosis of central venous catheter-related upper extremity deep venous thrombosis in symptomatic patients and for screening of asymptomatic thrombosis in this specific population [13]. However, some issues should be considered. In early and asymptomatic DVT, diagnosis by duplex scanning shows a decrease in accuracy. This is due to the fact that the fresh thrombus is not occlusive, has the same echogenicity as blood, and has a reduced consistency, therefore jeopardizing the compressibility test, the most sensitive test for DVT [1]. In these cases, duplex scanning should be performed 2-3 days later to confirm or exclude the diagnosis. In addition, the sensitivity and specificity of duplex scanning in vessels below the knee is not good. However, with improvements in echo machines and with meticulous technique, duplex scanning is highly accurate in diagnosing acute symptomatic deep vein thrombosis in lower extremities, thus invasive techniques are avoided in over 90% of the cases, even at the tibioperoneal level. There are no guidelines regarding the diagnosis of DVT, however some algorithms are adopted. In these algorithms, the duplex scan should initially be performed to accurately exclude or confirm DVT [4]. In the present study the duplex scan was the first method of choice for the referring physician to either confirm or exclude DVT and look for other pathologies. It is a convenient, safe and quick exam and most physicians prefer it to other methods when faced with patients presenting leg swelling.

Conclusion

Deep venous and superficial venous thromboses were diagnosed in 49% of the cases. In 30.9% of the cases, the duplex scan presented other pathologies.

Competing interests

The authors declare that they have no competing interests.

Authors' contributions

AO participated in the study design. GJF participated in data collection. EAV participated in data collection. PSDS participated in data collection. LAVB wrote and oriented the manuscript. All authors read and approved the final manuscript.

References

- 1. Giannini M, Rollo HA, Maffei FHA: Role of duplex scanning in the diagnosis of asymptomatic lower-extremity deep venous thrombosis. J Vasc Br 2005, 4(3):290-6.
- Fowkes FJI, Price JF, Fowkes FGR: Incidence of diagnosed deep venous thrombosis in the general population: systematic review. Eur J Vasc Endovasc Surg 2003, 25:1-5.
 Vora S, Ghosh K, Shetty S, Salvi V, Satoskar P: Deep venous throm-
- 3. Vora S, Ghosh K, Shetty S, Salvi V, Satoskar P: Deep venous thrombosis in the antematal period in a large cohort of pregnancies from western India. *Thrombosis Journal* 2007, 5:9.

- Dörffler-Melly J: Diagnostic strategies in deep venous thrombosis. Kardiovakuläre Medizin 2006, 9:110-115.
- 5. Kahn SR: The clinical diagnosis of deep venous thrombosis. Arch Intern Med 1998, 158:2315-2323.
- López JA, Kearon C, Lee AYY: Deep venous thrombosis. Hematology 2004:439-456.
- Huerta C, Johansson S, Wallander MA, Rodriguez LAG: Risk of myocardial infarction and overall mortality in survivors of venous thromboembolism. Thrombosis Journal 2008, 6:10.
- 8. Marik PE, Andrews L, Maini B: The incidence of deep venous thrombosis in ICU patients. Chest 1997, 111:661-64.
- Fraser DGW, Moody AR, Morgan PS, Martel AL, Davidson I: Diagnosis of lower-limb deep venous thrombosis: a prospective blinded study of magnetic resonance direct thrombus imaging. Ann Intern Med 2002, 136(2):89-98.
- Killewich LA, Bedford GR, Beach KW, Strandness DE Jr: Diagnosis of deep venous thrombosis. A prospective study comparing duplex scanning to contrast venography. *Circulation* 1989, 79:810-814.
- Miller N, Satin R, Tousignant L, Scheiner NM: A prospective study comparing duplex scann and venography for diagnosis of lower-extermity deep venous thrombosis. Cardiovasc Surg 1996, 4(4):505-508.
- Wagner R, Mattes J, Traindl O: Deep venous thrombosis in haemodialysis patients-a pointer to the presence of malignancy? Nephrol Dial Transplant 1996, 11:879-880.
- 13. Gaitini D, Bech-Razi N, Haim N, Brenner B: Prevalence of upper extremity deep venous thrombosis diagnosed by color duplex sonography in cancer patients with central venous catheter. J Ultrasound Med 2006, 25:1297-1303.

